

# PPCI WITH COMPLEX ANATOMY

**N. OKASHA, MD, FACC**

**CARDIOEGYPT 2018**



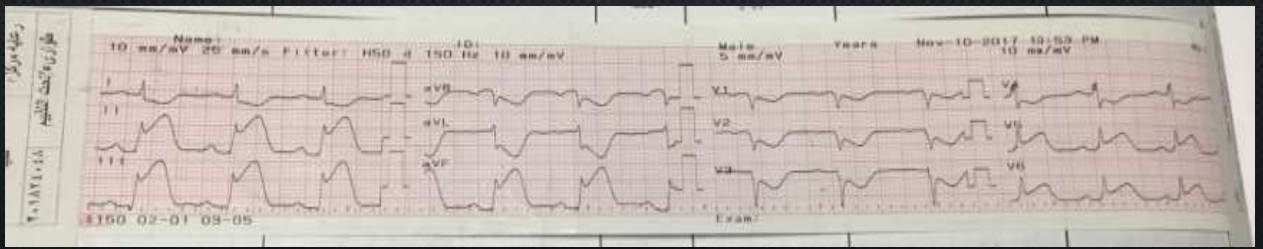

MALE 65 YEARS, DM, SMOKER, CHEST PAIN 10 HOURS, 80/50  
D-B 40 MIN



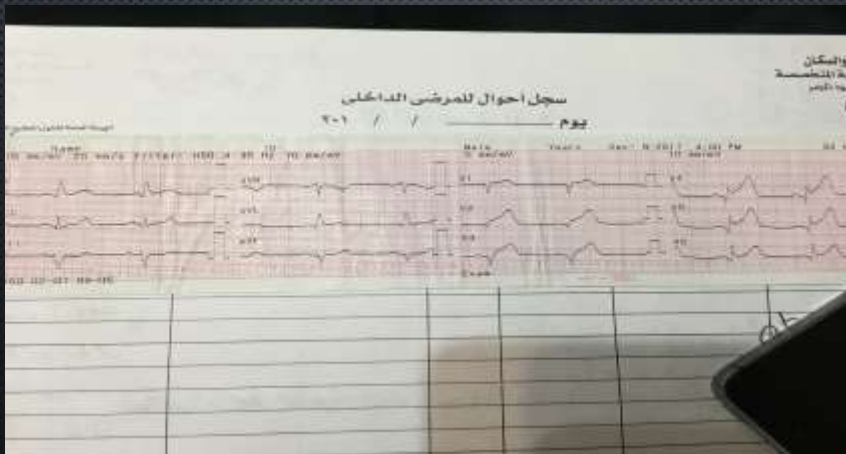

POST CABG 2000, OCCLUDED ALL SVG,  
10 YEARS, CS, ARRESTED AT ER, CPR, MECHANICAL  
VENTILATION, TO CATH LAB, ON CPR



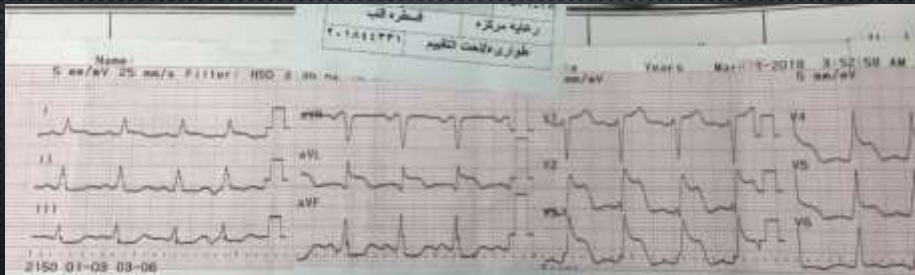

INFERIOR MI, FRIDAY MORNING, MARKED IRRITABILITY  
FEMALE, 63YS, DM, CHEST PAIN FOR YEARS, NO TTT,  
CHEST PAIN 8 HOURS, 90/60, D-B 60 MIN



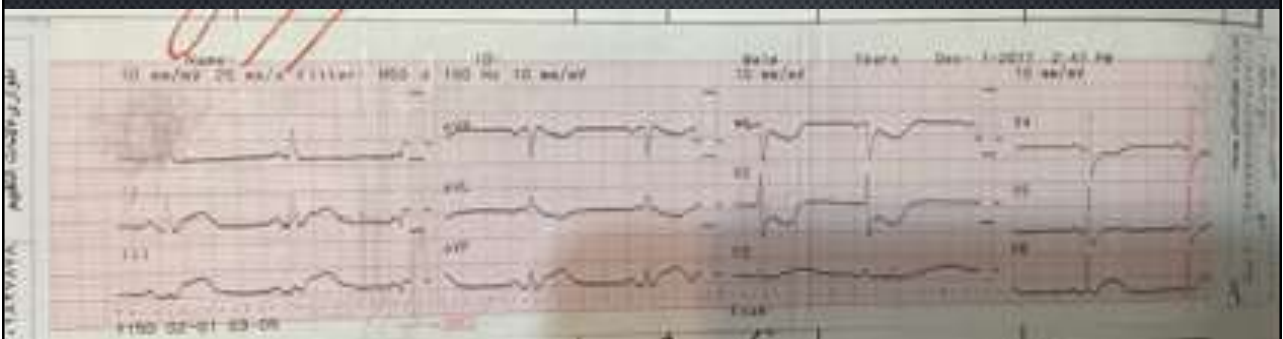

# IMMEDIATELY POST PCI THE PATIENT HAD ATTACK OF HEMATEMESIS-----CCU

- EXTUBATED AFTER 48 HOURS , SENT TO REGULAR WARD
- PREDISCHARGE PCI TO CTO LAD

## THANK YOU

